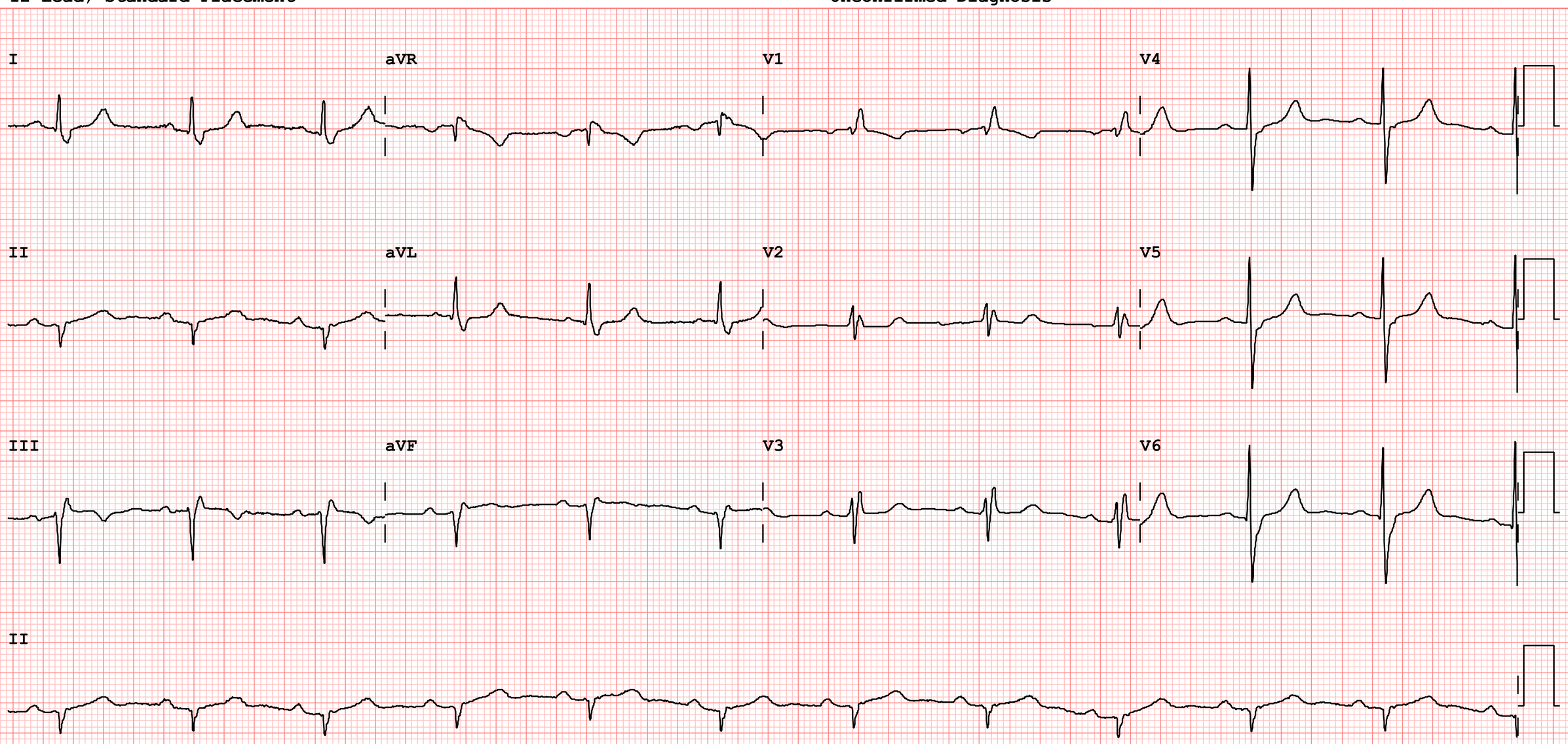
DIDDI VAJRAMMA 30/12/2021 16:39:17

85 Years Female SRINIVASA HEART CENTRE,HNK,WGL.

Rate	68	. SINUS RHYTHM.....normal P axis, V-rate 50- 99
RR	882	. RIGHT BUNDLE BRANCH BLOCK.....QRSd>120, terminal axis(90,270)
PR	180	. INFERIOR INFARCT, OLD.....Q >35mS, II III aVF
QRSD	129	. LATERAL LEADS ARE ALSO INVOLVED.....lat Q or ST-T abnormalities
QT	413	. BASELINE WANDER IN LEAD(S) V6
QTcB	440	
QTcF	431	
--AXIS--		
P	20	
QRS	-57	
T	21	

- ABNORMAL ECG -

12 Lead; Standard Placement Unconfirmed Diagnosis



Device: Speed: 25 mm/sec Limb: 10 mm/mV Chest: 10.0 mm/mV F 60~ 0.15-150 Hz 100B CL P?